# Outcome of Carpal Tunnel Release: a prospective study

Pradhan NMS; Khan JA; Acharya BM; Devkota P; Rajbhandari A

<sup>1</sup>Patan Hospital, Department of Orthopedics and Trauma

#### ABSTRACT

**BACKGROUND:** Carpal tunnel syndrome (CTS) is the most common peripheral entrapment neuropathy and is manifested by characteristic signs and symptoms resulting from median nerve compression at the carpal tunnel<sup>1</sup>. The diagnosis is essentially clinical, which is further confirmed by nerve conduction studies. Surgical release of the transverse carpal ligament is advised when conservative treatment fails.

**METHODS:** This prospective study evaluates the outcome of standard open carpal tunnel release performed at our center\* from June 2004 to July 2007. Thirty two patients with idiopathic carpal tunnel syndrome, with failed conservative treatments, either with NSAIDs and/or local infiltration with corticosteroid injections plus night splint, or recurrence after conservative treatment were subjected to open carpal tunnel release after getting approval from the local ethical committee and getting a written and informed consent from the patient. Clinical assessment was done pre-operatively and at 6 weeks, 3 months and 6 months following the procedure and included the two-point discrimination test at the tip of the index finger and Boston questionnaires as an outcome measurement of symptoms severity. All the patients were followed up for a period of six months.

**RESULTS:** All the patients presented improvement in the postoperative evaluations in all the analyzed parameters.

**CONCLUSION:** Open carpal tunnel release is a safe and effective method for the treatment of CTS and can be carried out when the conservative means fail to relieve the symptoms.

KEY WORDS: carpal tunnel syndrome, entrapment neuropathy, surgical decompression

## INTRODUCTION

Carpal tunnel syndrome (CTS) is the most common peripheral entrapment neuropathy and is manifested by characteristic signs and symptoms resulting from median nerve compression at the carpal tunnel<sup>1</sup>. Diagnosis is essentially clinical and is confirmed by the nerve conduction studies. The treatment can be conservative, with NSAIDs, corticosteroid infiltration, and/or wrist splinting, or surgical, with the open or endoscopic release of the transverse carpal ligament<sup>2</sup>.

The surgical treatment is indicated when non-operative management fails, when symptoms are persistent for more than one year and when there is a neurological deficit (motor or sensory), or when there is recurrence of symptoms after a temporary relief with any of the conservative treatments. It has been shown by the clinical trials that there is no significant advantage of the endoscopic procedure over the conventional one<sup>4</sup>. The open surgical release of the carpal tunnel still remains

the gold standard of the treatment of the carpal tunnel syndrome<sup>3,4</sup>.

## MATERIALS AND METHODS

Appropriate informed consent was obtained both verbally and in written form from each patient prior to surgery. The diagnosis of CTS was preliminarily based on symptoms and findings on physical examination. Clinical examination included the presence of typical sensory symptoms, Tinel's sign, Phalen's and Durkan's tests, sensory testing by two-point discrimination at the tip of the index finger, muscle testing and examination of thenar atrophy. The diagnosis was further confirmed by nerve conduction studies.

Inclusion criteria for the study included all patients with idiopathic CTS admitted at the Department of Orthopedics at Patan Hospital from June 2004 to July 2007. Exclusion criteria included inability to complete a self-administered questionnaire; a previous carpal tunnel release; occurrence of medical conditions associated with increased incidence of CTS like diabetes mellitus and hypothyroidism; wrist trauma or surgery; musculoskeletal, metabolic or autoimmune disorders; presence of space-occupying lesions at the wrist identified before or during surgery and pregnancy.

Conservative treatment was adopted for at least six weeks and included wrist splinting at neutral angle and use of non-steroid anti-inflammatory drugs, oral neurotrophic and local infiltration with corticosteroid infiltration (40mg of Methylprednisolone acetate). The surgical treatment was carried out in patients with failed conservative treatment and with recurrence after the discontinuation of the treatment or return to work.

All the patients included in the study had open carpal tunnel release under regional or general anesthesia with upper-arm tourniquet. All the surgeries were performed by the same surgeon. A standard 3-cm incision was made in the palm along a line projected proximally from the interspace between the middle and ring finger, paralleling the thenar crease without transgressing the wrist flexion crease. After the retinaculum section, the manipulation of the median nerve was limited to the inspection to discard any additional extrinsic compression. The wound was closed with interrupted 3.0 nylon sutures. All patients received the same immediate postoperative care. Each wrist was bandaged with a bulky dressing and light compressive bandage for 72 hours, which was changed to the light compression dressing and the patients were encouraged to move their hands and fingers freely. No splint was used post-operatively<sup>5</sup>. The sutures were removed at 2 weeks post-operatively. No patients were referred to the physiotherapy department for physiotherapy.

The evaluations were performed pre-operatively, at 6 weeks, 3 months and 6 months after the surgery. All of the subjects were examined by the same author. Each patient completed the first section of a validated questionnaire described by Levine et al.<sup>6</sup>, named Boston questionnaire (BQ). Static two-point discrimination was measured using a two-point discriminator applied to palmar surface of the index finger distal phalange. As well as in the evaluation through the described scales, the two-point discrimination was evaluated pre and post-operatively.

Statistical analyses were performed by using SPSS 16 for windows using student paired t-test. The level of significance was set at p < 0.05.

#### RESULTS

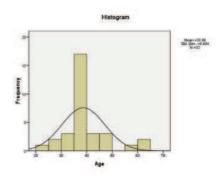

Fig. 1: Age distribution

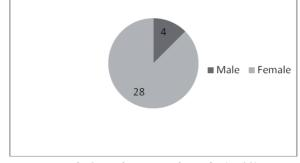

Fig 2: Male to Female Ratio (n=32)

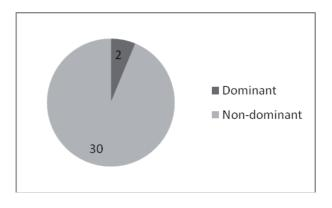

Fig 3: Involvement of the dominant hand

Thirty-two patients fulfilled the inclusion criteria during the study period. We had two exclusions in this study, one patient with classical symptoms who presented with an old healed Colles' fracture and a patient who was found to have a large ganglion arising from the flexor digitorum sublimes tendon sheath inside the carpal tunnel. There were no post-operative median nerve lesions, wound dehiscence, infection or tendon injuries. There was no recurrence at six months follow up.

The ages of the patients ranged from 22 to 62 years and averaged 39 years. There were twenty-eight female compared to 4 males. The dominant hand was involved in thirty cases. Five patients had bilateral involvement, but were operated only on the dominant side, which happened to be the most severe side.

Table 1: Two Point Discrimination and BostonQuestionnaire Results

	Pre-op	6weeks
Two Point Discrimination	5.83	5.18
Functional Severity Score(FSS)	2.76	2.31
Symptom Severity Score(SSS)	3.8	2.9
Symptom Intensity Score(SIS)	3.53	2.57

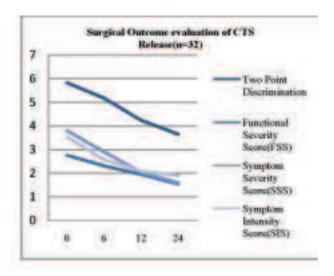

Fig. .Surgical Outcome Evaluation of CTS Release

The average 2-point discrimination score improved from  $5.83\pm2.80$  mm before surgery to  $3.65\pm1.19$  mm after surgery. The SSS improved from 3.8 to 1.59; the SIS improved from 3.53 to 1.90 and the FSS improved from 2.76 to 1.54 after six months. There was a gradual improvement in the functional outcome as well as the OUTCOME OF CARPAL TUNNEL RELEASE: A PROSPEC-TIVE STUDY, Pradhan NMS; Khan JA; Acharya BM; Devkota P; Rajbhandari A

symptoms, both in terms of severity and intensity after surgery in all the patients.

## DISCUSSION

Carpal tunnel syndrome is the most common entrapment neuropathy and often occurs after the age of 30 years, with women been affected three to six times more than men<sup>8,9</sup>. A large proportion of patients fail to respond to conservative treatment and, in this population, carpal tunnel decompression with division of the transverse carpal ligament has been a highly successful procedure<sup>2,3,4</sup>. While the patient satisfaction is usually

12weeks	24weeks	Significance
4.24	3.65	< 0.001
1.95	1.54	< 0.001
2.04	1.59	< 0.001
2.09	1.9	< 0.001

high with the surgery, potential complications do exist and includes pain and scar discomfort, wound dehiscence, bowstringing of the flexor tendons and inclusion of the median nerve within the postoperative scar<sup>10-13</sup>.

To minimize these complications, most surgeons immobilize patients' wrists for 1 to 4 weeks following open carpal tunnel surgery 14. On the other hand, some authors recommend precocious mobilization of wrist and fingers after the surgery in order to enable the free longitudinal nerve movement in the surgical bed, what should avoid possible adherences from neighboring structures<sup>6,16</sup>. However, the literature shows no statistically significant differences in results between the splint or non-splint groups<sup>5,14</sup>. Finally, Finsen et al. reported no significant differences between post-operative immobilization and non-immobilization after open carpal tunnel release in 82 wrists<sup>5</sup>. In our study we have not immobilized the wrist post-operatively.

The evaluations were performed subjectively with validated questionnaire described by Levine et al.<sup>6</sup> named Boston questionnaire (BQ). BQ is a self-reported questionnaire

designed to evaluate the outcome specifically in CTS and has been found to be reproducible, internally consistent and responsive to clinical change<sup>6,7</sup>. In the first section of this scale, the symptom score is determined from 11 questions regarding different attributes of pain, tingling and numbness with each answer scoring between 1 (no symptom) and 5 (very severe symptoms). The intensity of symptoms (tingling, burning pain and numbness) was evaluated by another scale (Symptom Intensity Scale -SIS). This was done by asking the subjects to rate each symptom on an interval scale from 0 to 4, with zero indicating "no symptom" and 4 indicating "intolerable symptom". For both questionnaires the results were expressed as a mean score for the answered questions. The functional status of the patient was evaluated with the second part of the question: FSS (Functional Severity Scale). The objective evaluation was performed using the Two Point Discrimination Test.

It is important to remind that the related studies, including ours, evaluated only patients with idiopathic CTS. The selected patients had undergone numerous conservative measures of treatment before finally having to undergo surgical treatment because of increasing severity of the symptoms as well as the loss of function. In this patient subpopulation, the adverse effects of surgery on the flexor tendon mechanics such as bowstringing of the tendons are known but they are very rare and seldom lead to serious problems<sup>17,18</sup>. It is not clear if the non-immobilization treatment can affect the recovery after surgery in patients where there is an associated rheumatologic condition like basal joint arthritis<sup>18</sup>. Additional studies are necessary to evaluate if similar results are observed in this kind of patient.

In conclusion, if we consider the evaluated parameters, our results suggest that open carpal tunnel release is a safe and reliable procedure in the treatment of idiopathic CTS. OUTCOME OF CARPAL TUNNEL RELEASE: A PROSPEC-TIVE STUDY, Pradhan NMS; Khan JA; Acharya BM; Devkota P; Rajbhandari A

#### REFERENCES

- 1. Dawson DM. Entrapment neuropathies of the upper extremities. N Engl J Med 1993;329:2013.
- 2. Shapiro S. Microsurgical carpal tunnel release. Neurosurgery 1995; 37:66-70.
- Scholten RJ, Gerritsen AA, Uitdehaag BM, van Geldere D, de Vet HC, Bouter LM (2004). "Surgical treatment options for carpal tunnel syndrome". Cochrane Database Syst Rev (4): CD003905.
- R. D. Ferdinand, J. G. B. MacLean. Endoscopic versus open carpal tunnel release in bilateral carpal tunnel syndrome. J Bone Joint Surg [Br] 2002;84-B:375-9.
- Finsen V, Andersen K, Russwurm H. No advantage from splinting the wrist after open carpal tunnel release: a randomized study of 82 wrists. Acta Orthop Scand 1999;70:288-292.
- 6. DW Levine, BP Simmons, MJ Koris, LH Daltroy, GG Hohl, AH Fossel and JNKatz. A self-administered questionnaire for the assessment of severity of symptoms and functional status in carpal tunnel syndrome. J Bone Joint Surg Am. 1993;75:1585-1592.
- Greenslade JR, Mehta RL, Belward P, Warwick DJ. Dash and Boston questionnaire assessment of carpal tunnel syndrome outcome: what is the responsiveness of an outcome questionnaire? J Hand Surg (Br) 2004; 29:159-164.
- Akelman E, Weiss AC. Carpal tunnel syndrome. Etiology and endoscopic treatment. Orthop Clin North Am 1995;26:769-786.
- Gomes I, Becker J, Ehlers JA, Kapczinski F, Nora DB. Seasonal distribuiton and demographical characteristics of carpal tunnel syndrome in 1039 patients. Arq Neuropsiquiatr 2004;62:596-599.
- McDonald RI, Lichtman DM, Hanlon JJ, Wilson JN. Complications of surgical release for carpal tunnel syndrome. J Hand Surg 1978;3:70-76.

OUTCOME OF CARPAL TUNNEL RELEASE: A PROSPEC-TIVE STUDY, Pradhan NMS; Khan JA; Acharya BM; Devkota P; Rajbhandari A

- Richman JA, Gelberman RH, Rydevik BL, et al. Carpal tunnel syndrome: morphological changes after release of the transverse carpal ligament. J Hand Surg (Am) 1989;14:852-857.
- 12. Gelberman RH, Eaton RG, Urbaniak JR. Peripheral nerve compression. J Bone Joint Surg (Am) 1993;12:1854-1878.
- 13. Netscher D, Mosharrafa A, Lee M, et al. Transverse carpal ligament: its effect on flexor tendon excursion, morphologic changes of the carpal canal, and on pinch and grip strengths after open carpal tunnel release. Plast Reconstr Surg 1997;100:636-642.
- Bury TF, Akelman E, Weiss AC. Prospective, randomized trial of splinting after carpal tunnel release. Ann Plast Surg 1995;35:19-22.

- Cook AC, Szabo RM, Birkholz SW, King EF. Early mobilization following carpal tunnel release: a prospective randomized study. J Hand Surg (Br) 1995;20:228-230.
- Nathan PA, Meadows KD, Keniston RC. Rehabilitation of carpal tunnel surgery patients using a short surgical incision and an early program of physical therapy. J Hand Surg (Am) 1993;18:1044-1050.
- Kiritsis PG, Kline SC. Biomechanical changes after carpal tunnel release: a cadaveric model for comparing open, endoscopic, and step-cut lengthening techniques. J Hand Surg (Am) 1995;20:173-180.
- Freeland AE, Tucci MA, Barbieri RA, Angel MF, Nick TG. Biochemical evaluation of serum and flexor tenosynovium in carpal tunnel syndrome. Microsurgery 2002;22:378-385.

Dr. Nabees Man Singh Pradhan, Consultant Orthopedic Surgeon, Department of Orthopedics and Trauma, Patan Hospital E-mail: nabeesman@yahoo.com